







USHA WELFARE TRUST
for the happiness of others.



एक्स-रे विभाग : सफदरजंग अस्पताल, नई दिल्ली
X-RAY DEPARTMENT : SAFDARJUNG HOSPITAL, NEW DELHI

रोगी का नाम Name of Patient	आयु Age	स्त्री/पुरुष Sex	वार्ड Ward	बिस्तर संख्या Bed No.	यूनिट Unit	मासिक आय Monthly Income
--------------------------------	------------	---------------------	---------------	--------------------------	---------------	----------------------------

Perthik

ओ.पी.डी.
OPD

रु.
Rs.

भेजने वाले
Referred by

ओ.पी.डी. नं./चि.रि.वि. संख्या

OPD No./MRD No.

सी.जी.एच.एस. टोकन नम्बर
CGHS Token No.

किस अंग विशेष की जांच होगी है
Exact part to be examined

184219

तारीख
Date

02/01/25

संक्षिप्त रोग संबंधी नोट
Short Clinical Notes

Plz give GA AFB
report

चिकित्सा अधिकारी के हस्ताक्षर
Signature of Medical Officer

रोग संबंधी निदान
CLINICAL DIAGNOSIS

पद
DR. HIMANSHI RAO
Designation
PG Resident
Department of Paediatrics
VMHC & Safdarjung Hospital
New Delhi - 110029

एक्स-रे नम्बर
X-RAY No.

ले गई फिल्म का नम्बर और आकार
No. and size of films :

GA → 30/14/24

क्लिनिकियन
Clinician

MICROSCOPY FOR AFB

स्कारात्मक / नकारात्मक

एक्स-रे की रिपोर्ट
X-RAY REPORT

~~स्कारात्मक~~ / **NEGATIVE**

Duplicate Report → 2/5/2025

एक्स-रे विशेषज्ञ
Radiologist

उचित

UHID: 20241531876 DEO Name: Mr. RAJIV KUMAR TOKEN NO : 101

DATE: 28-12-2024 03:44:03 PM General

KARTIK Department: NEB CASUALTY-SJH

Age: 2Y (Male)

SO SEVRAM

Mobile No: *****679

Address: 96 MEHLWARA WARD NO 3, Damoh, MADHYA PRADESH, INDIA

MLC / No. 1456

F/S/W/H/D of

रक्त/sex

आयु/Age

28/12/24

पता/Address

Kartik

निदान/Diagnosis

उपचार/Treatment

तारीख

Date

28/12/24

MLC Cox - curried.

remove injury & vehicle +
moving to move lower limb

? post traumatic myelitis

admit.

↓ Ward 8/6

ABHAY SAPRA
PG Resident
Department of Paediatrics
& Safdarjung Hospital
Delhi-110029



भाग्योदय तीर्थ धर्मार्थ न्यास

* धर्मालय * चिकित्सालय * महाविद्यालय * हृदयालय

आपके स्वस्थ भविष्य के लिये।



Name: Kartik Ahirwar 2y

Patient ID: 550406

Age / Sex: 002Y / F

Ref. Physician: Dr Deepanshu Dubey DM Neuro.

Scan Date & Time: Dec 25, 2024 - 11:36 AM

MRI Study of Dorsal Spine And Screening Of Whole Spine

There is bulky cord shows diffuse intramedullary hyperintensity extending from C6 vertebral body up to the conus medullaris region.

Spinal contour is well maintained. Vertebrae show normal signal pattern.

Intervertebral discs show normal height, contour and signal intensity..

Spinal canal and thecal sac dimensions are within normal limits.

No intra or extra spinal mass seen. Neural foramina show a normal appearance bilaterally.

No ligamentum flavum hypertrophy or facet arthropathy. Pre and para vertebral soft tissues appear normal.

Whole spine screening - Unremarkable.

IMPRESSION:

- There is bulky cord shows diffuse intramedullary hyperintensity extending from C6 vertebral body up to the conus medullaris region Suggest likely possibility of myelitis.

Dr. Mahesh Kasat (M.B.B.S., M.D.)

Consultant Radiologist

Investigations have their limitations. Solitary pathological/Radiological and other investigations never confirm the final diagnosis. They only help in diagnosing the disease.



1620127
27/12/24

संज्ञक-1/S.J.H.-1

UHD:20241528693 DEO Name : Mr. SAHIL DEO NEB TOKEN NO : 76
DATE: 27-12-2024 02:12:23 PM General
KARTIK Department : NEB CASUALTY-SJH
Age : 2Y (Male)
S/O SEVRAM
Mobile No : *****052
Address: 96, MEHLWARA WARD NO. 3, Darnah, MADHYA PRADESH, INDIA
CASUALTY AND EMERGENCY/HALL 2
PAED/EMG Paediatrics HALL 2
Barcode
No. OUTSIDE MLC 1456

DELHI

Outside MLC
1456

M.L.C.

Income.....
पति/Address
24

निदान/Diagnosis

तारीख
Date

27/12/24

C/o inability to lift left
injury @ head & back on
19/12/24 (run over by vehicle)

f/b paraparesis

Adv. Nil active paed sx intervention
Refer to Neuroex.

Dr. Kish Kumar Dahiya
Junior Resident
Department of Paediatric Surgery
VMMC & Safdarjung Hospital
New Delhi-110029

एक्स-रे विभाग : सफदरजंग अस्पताल, नई दिल्ली
X-RAY DEPARTMENT : SAFDARJUNG HOSPITAL, NEW DELHI

रोगी का नाम Name of Patient	आयु Age	स्त्री/पुरुष Sex	वार्ड Ward	बिस्तर संख्या Bed No.	यूनिट Unit	मासिक आय Monthly Income
Kartik	27	M	Neurology ओ.पी.डी. OPD			रु. Rs.

भेजने वाले Referred by	ओ.पी.डी. नं./चि.रि.वि. संख्या OPD No./MRD No.	सी.जी.एच.एस. टोकन नम्बर CGHS Token No.
DDP	27693	

किस अंग विशेष की जांच होगी है Exact part to be examined	तारीख Date
X-ray Spine Cervical	27/12/24

संक्षिप्त रोग संबंधी नोट
Short Clinical Notes

injury to head

रोग संबंधी निदान
CLINICAL DIAGNOSIS

चिकित्सा अधिकारी के हस्ताक्षर
Signature of Medical Officer
Dr. A. K. SINGH
M.Ch. Neurosurgery
Dep. Surg. Safdarjung Hospital
New Delhi-110029

एक्स-रे नम्बर
X-RAY No.

ली गई फिल्म का नम्बर और आकार
No. and size of films :

टैक्नीशियन
Technician

एक्स-रे की रिपोर्ट
X-RAY REPORT

161037

27-12-24

एक्स-रे विशेष
Radiologist

INITIAL ASSESSMENT FORM PEDIATRIC EMERGENCY ROOM ER-2

Name	Kartik		
Age/Gender	24 M	Weight	7.6
S/D of	Swam		
Date/Time	28/12/24	MLC	
Informant	Mother	Y N	

Chief Complaints: RTA (Run over by vehicle) 19/12/24

INITIAL EVALUATION (PAT)



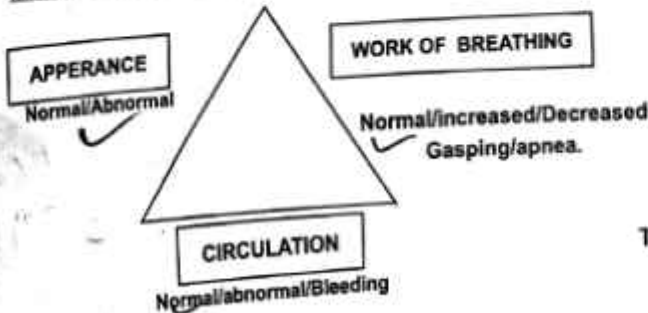

CLASSIFICATION AFTER PAT

Respiratory distress
Respiratory failure
Shock- Compensated/De-compensated
Cardiopulmonary failure/arrest
CNS system/ metabolic dysfunction

TRIAGE CATEGORIZATION RED YELLOW GREEN ✓

PRIMARY EVALUATION (ABCDE) ASSESSMENT PENTAGON

Airway	Breathing	Circulation
Open and stable: Open but unstable: ✓ Obstructed:	RR: 21 Efforts: Normal/Poor/Increased Auscultation: Normal/Poor/Differential Added sounds: None/stridor/wheeze/crackles SpO2 (room air): 99%	HR/PR: 121 CFT: 2-3 BP: Peripheral pulses: Good/poor Central pulses: Good/poor Skin Temperature: Warm/cool ECG:
Disability	Exposure	
GCS: 15/15 Pupil Size: Reaction: none Motor activity: Normal & symmetrical/Asymmetrical/posturing/Flaccidity/Seizure/EPS Blood sugar: 121	Temperature: 37.4 Colour: Normal/pallor/cyanosis/mottled Any other skin lesions: Petechiae/bleeding/rash/pustules/abscess/any other	

History of present illness:

child was run over by a vehicle (bus), after which the child developed pain of lower limbs, pain & bladder fullness of some internal.

Ortho call

29/12/24

adm 28/12/24
3:44 PM

↓
unit - ?

To DO:

Orthopedic Dent
Name & PT
Dellhi

Dr. Imran

We have this at research / 24/11
D Post traumatic myelitis.

RW xray spine &
MRI attached

I do not needful

Thank you
Don WIS

No orthopedic history.

This is ortho with ^{mm} - Thanks

Record of 28-12-2024

4:46 PM

HAY SAPRA
PG Resident
Paediatrics
& Sarda Jung Hospital
Delhi-110029

UHID:20241525212 DEO Name : Mr. MEENU BATRA NEB
TOKEN NO : 121

संक्र-1/S.J.H.-1

DATE: 26-12-2024 04:46:09 PM General

KARTIK Department : NEB CASUALTY-SJH

Age : 2Y (Male)

NO SRI RAM

Mobile No : *****052

Address: NORTDA SEC-1/65, Ghatam Boda Nagar, UTTAR PRADESH,
INDIA



NON MLC

CASUALTY AND
EMERGENCY/HALL 2
PAED+MG Paediatrics HALL 2

श्री
V DELHI

आय/Income

नाम/Name

Kartik

पिता/पुत्र/पत्नी/पति/पुत्री

F/S/W/H/D of

लिंग/Sex

आयु/Age

पता/Address

rylon.

निदान/Diagnosis

तारीख

Date

26/12/24

उपचार/Treatment

AM/O fall from stairs on
19/12/24 NO LOC / seizure ENT
vomit as per mother (Kunam)
& Mama (Monu)
A/E GC fairer complexion.
PIA - soft, NT, ND = 8/LL
No bony crepitus (+)
Chest - 6/LL A/E (+)
Pardis

DR. SHIVANI
Junior Resident
Dept. of Paediatric Surgery

MMC & Sardarjung Hospital
New Delhi 110029

Refer to N. SK. & Reds med.

MGIPMRND-524SJH-30.08.2019-10,000 Pad x 100 Sheets.

Dr. Shafeek.

(Reds x. SK)



Scanned with OKEN Scanner

20/10/24 - NSSA

Head injury due
to RTA

No wound

No laceration

No fracture

No internal injury

No

No surgery
No intervention
No present



Dr. Sayan Basak
M.D.

Dept. of Neurology
VMMC & Safdarjung Hospital
New Delhi-110029

एक्स-रे विभाग : सफदरजंग अस्पताल, नई दिल्ली
X-RAY DEPARTMENT : SAFDARJUNG HOSPITAL, NEW DELHI

रोगी का नाम Name of Patient	आयु Age	स्त्री/पुरुष Sex	वार्ड Ward	बिस्तर संख्या Bed No.	यूनिट Unit
Perthik					
			ओ.पी.डी. OPD		

भेजने वाले Referred by	ओ.पी.डी. नं./चि.रि.वि. संख्या OPD No./MRD No.	सी.जी.एच.एस. CGH
किस अंग विशेष की जांच होगी है Exact part to be examined	184217	तारीख Date

संक्षिप्त रोग संबंधी नोट
Short Clinical Notes

रोग संबंधी निदान
CLINICAL DIAGNOSIS

एक्स-रे नम्बर
X-RAY No.

ली गई फिल्म का नम्बर और आकार
No. and size of films :

टेक्नीशियन
Technician

MICROSCOPY FOR AFB

सकारात्मक / नकारात्मक

एक्स-रे की रिपोर्ट
X-RAY REPORT

~~POSITIVE~~ / **NEGATIVE**

Duplicate Report → 2/5/2025

चिकित्सा अधिकारी
Signature of Med

पद
Designation
DR. HIMANSHI RAO
PG Resident
Department of Paediatric
VMMC & Safdarjung Hosp
New Delhi - 110029